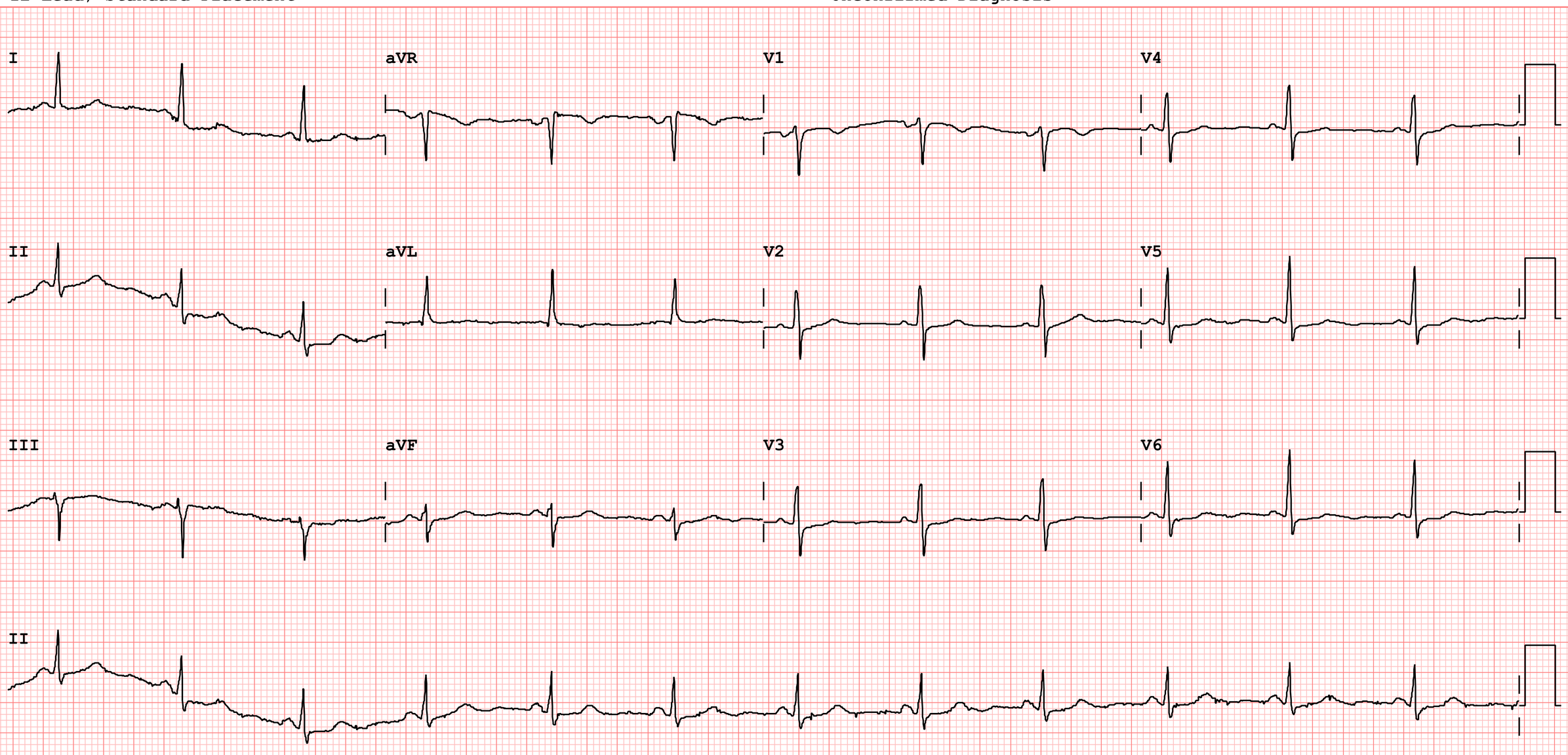
NARSETTY NIRMALA DEVI 23/04/2021 17:27:36

73 Years Female SRINIVASA HEART CENTRE,HNK,WGL.

Rate	73	. SINUS RHYTHM	normal P axis, V-rate 50- 99
RR	822	. ABNORMAL R-WAVE PROGRESSION, EARLY TRANSITION	QRS area>0 in V2
PR	120	. BORDERLINE T ABNORMALITIES, ANTERIOR LEADS	T flat or neg, V2-V4
QRSD	89		
QT	421		
QTcB	464		
QTcF	449		
--AXIS--			
P	48		
QRS	-6		
T	50		

- BORDERLINE ECG -

12 Lead; Standard Placement Unconfirmed Diagnosis



Device: Speed: 25 mm/sec Limb: 10 mm/mV Chest: 10.0 mm/mV F 60~ 0.15-150 Hz 100B CL P?